

# SPIDER ANGIOMA



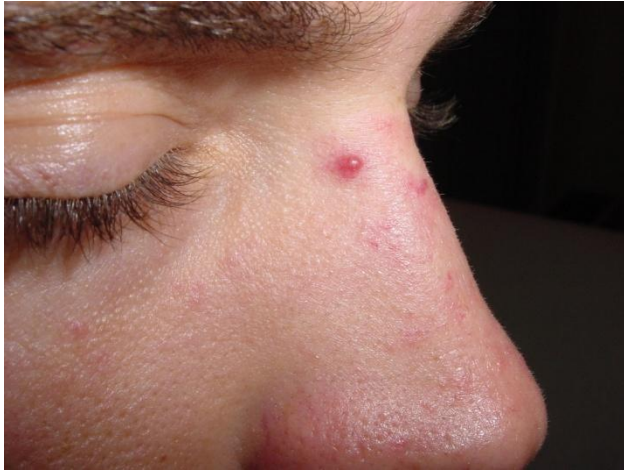

**BEFORE**



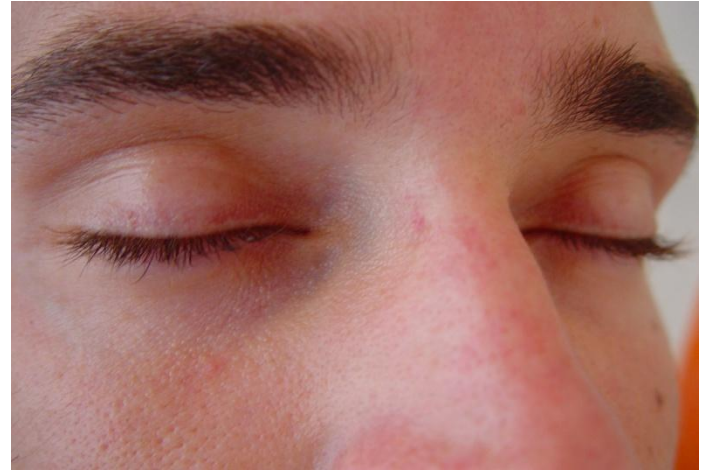

**AFTER**

# CHERRY ANGIOMA



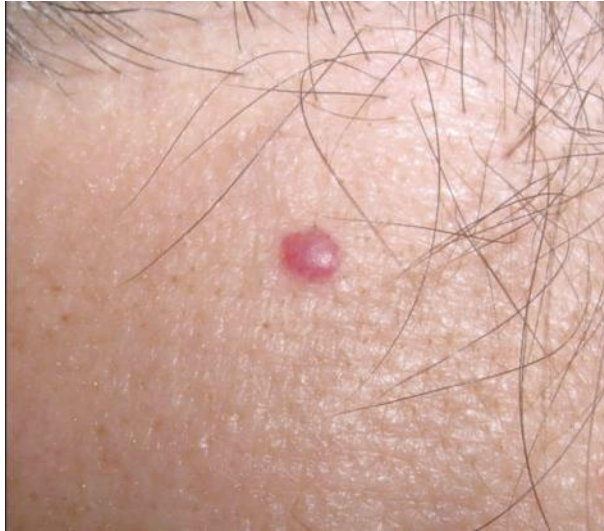

**BEFORE**



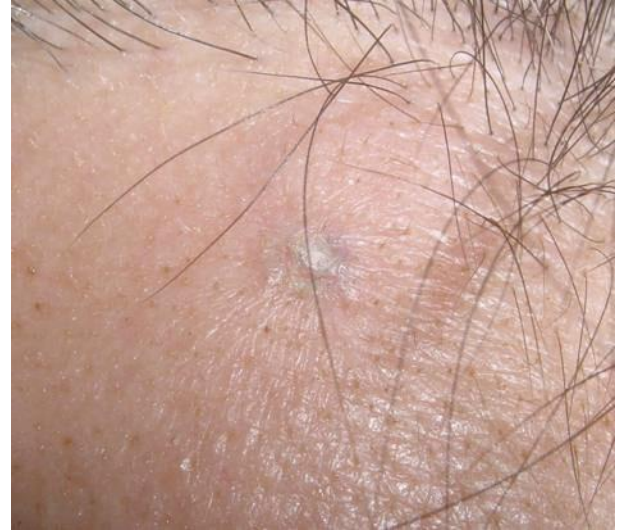

**AFTER**

# INTRADERMAL NEVUS



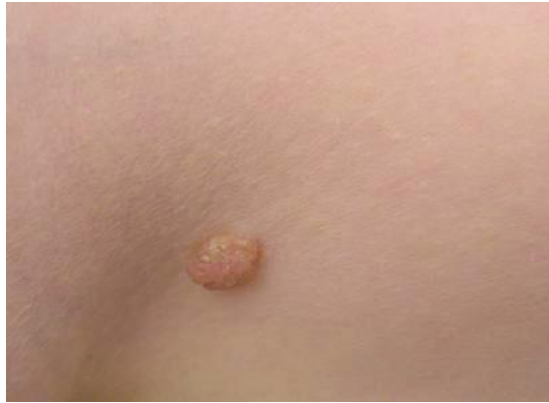

**BEFORE**



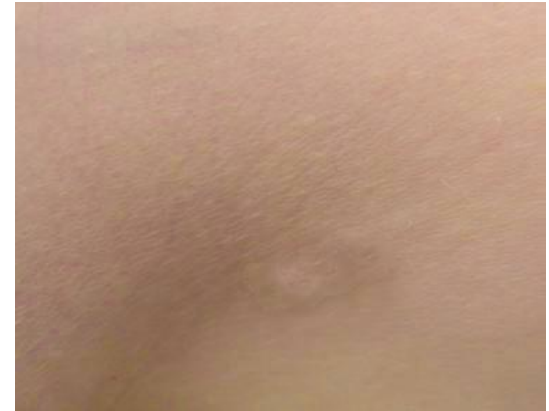

**AFTER**

# RHINOPHEMA



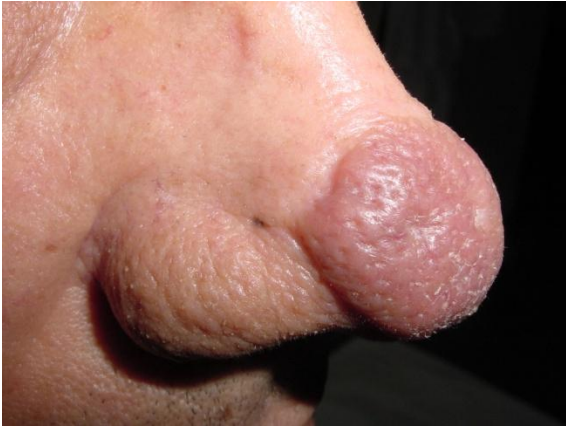

**BEFORE**



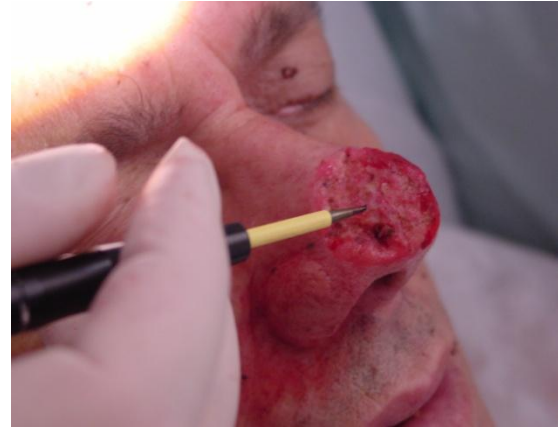

**AFTER**

# VERRUCOUS VULGARIS



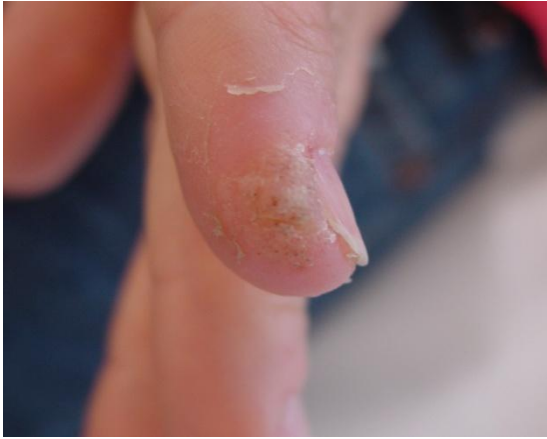

**BEFORE**



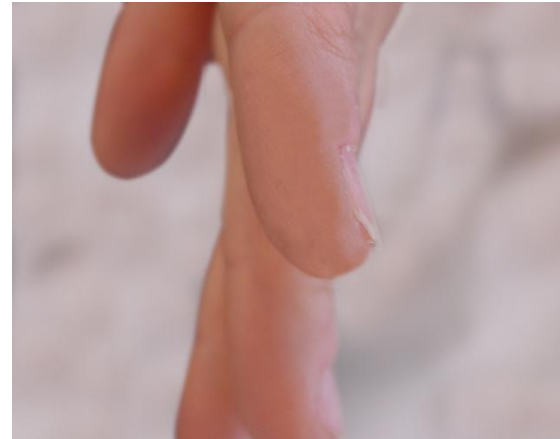

**AFTER**

# XANTHELASMA



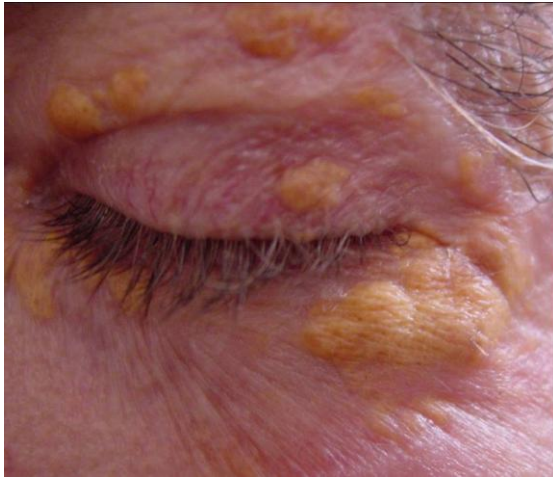

**BEFORE**



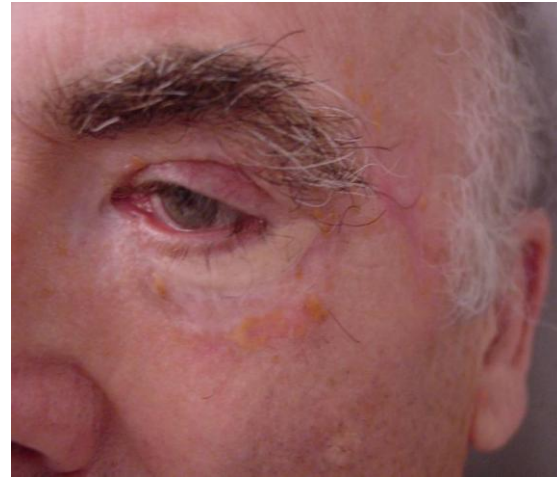

**AFTER**

# BLEPHAROPLASTY



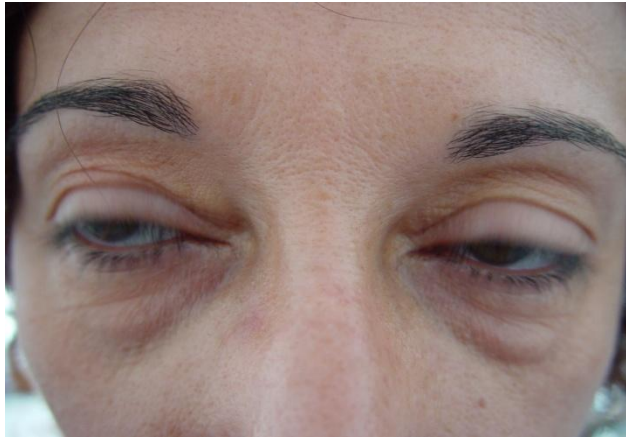

**BEFORE**



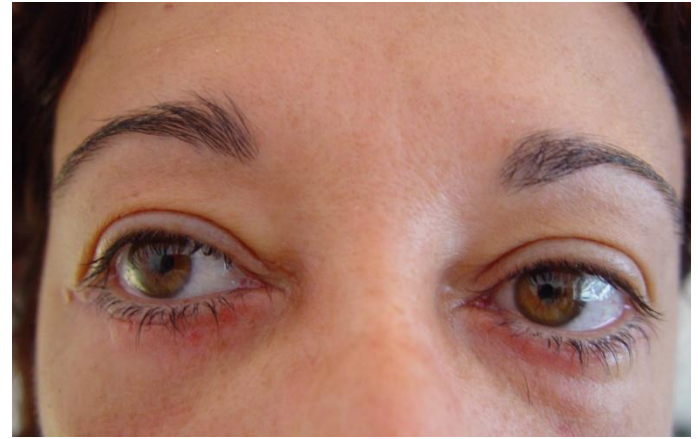

**AFTER**

# CHALAZION



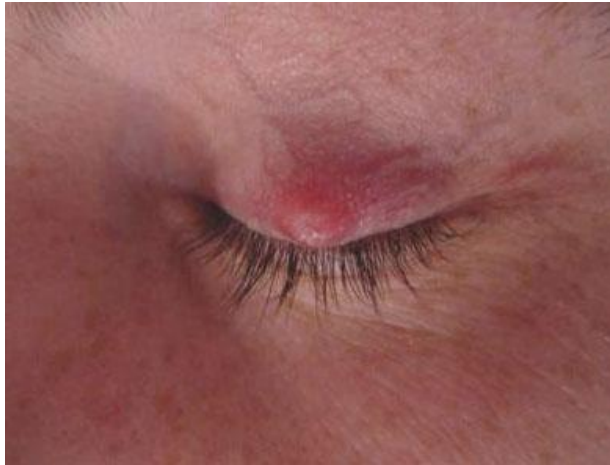

**BEFORE**



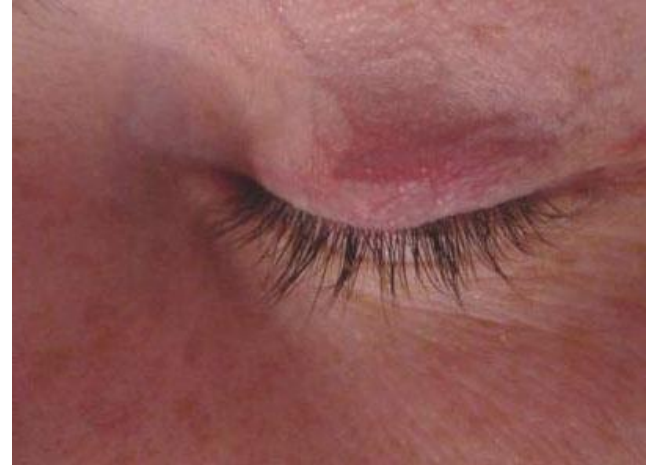

**AFTER**



# FLAT WART



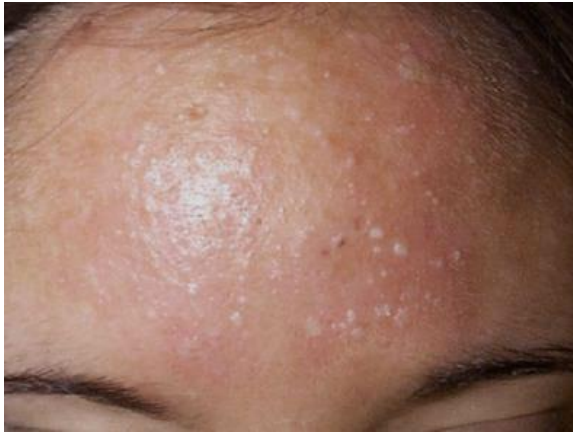

**BEFORE**



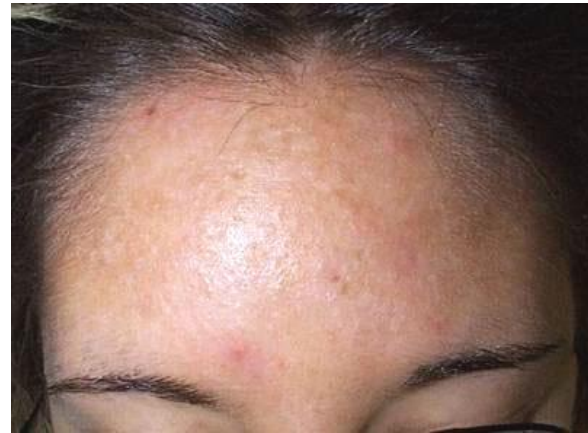

**AFTER**

# PLANTAR WART

BEFORE



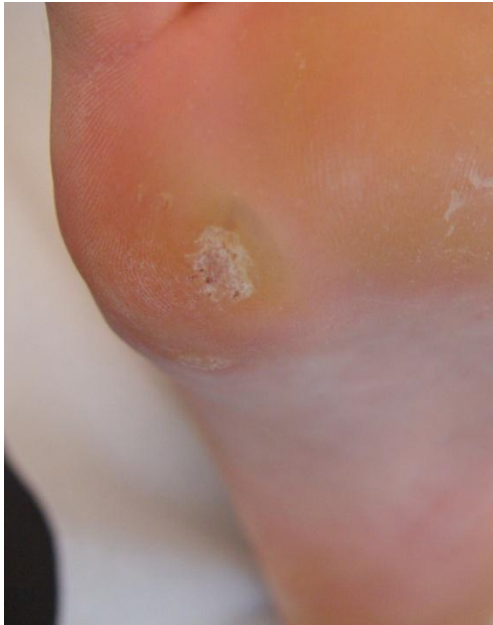

AFTER



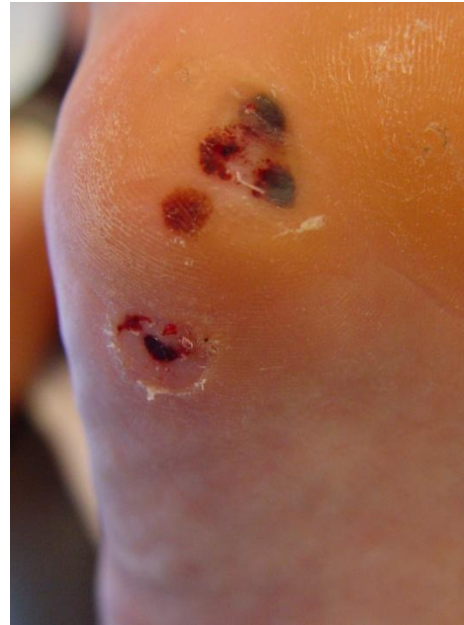

# TELENGIECTASIA



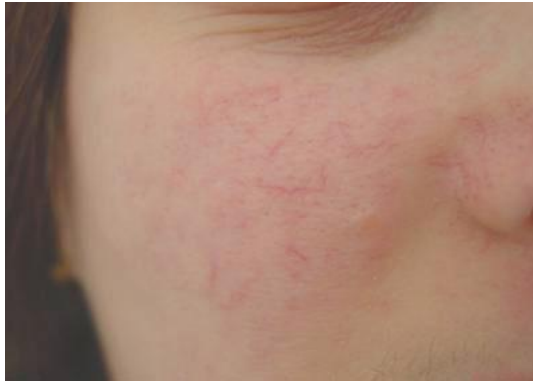

**BEFORE**



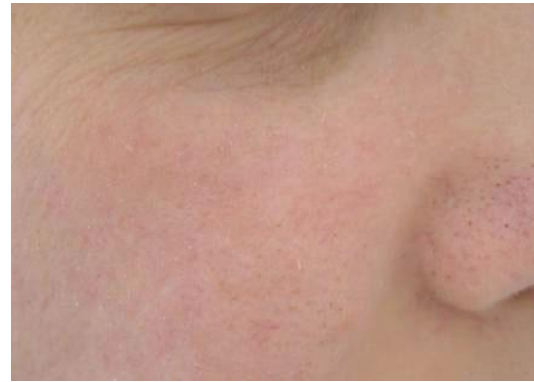

**AFTER**

# INGROWING NAIL



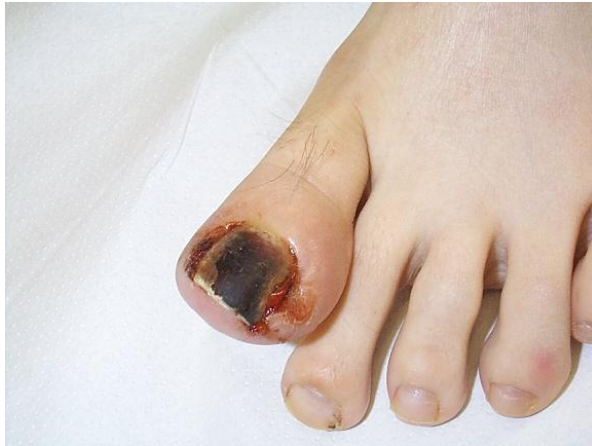

**BEFORE**



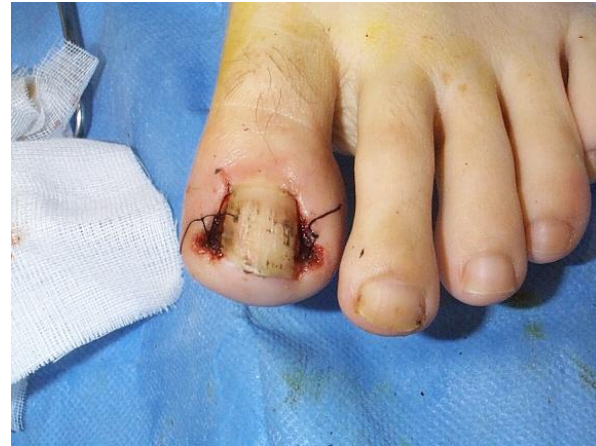

**AFTER**

# PEDUNCULATED FIBROMA



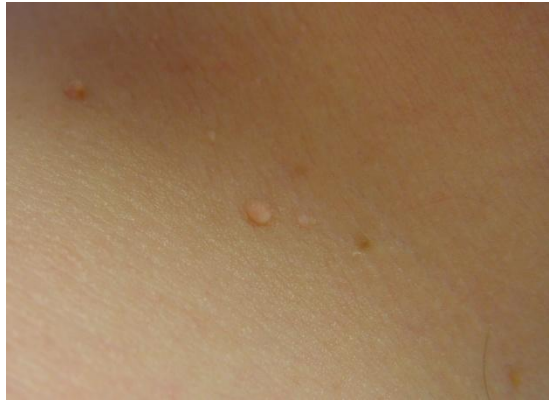

**BEFORE**



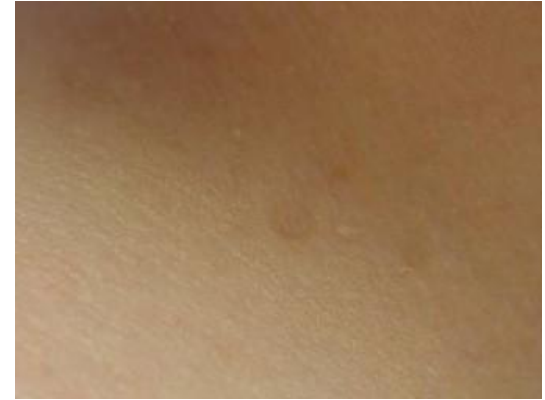

**AFTER**

# SENILE LENTIGINES



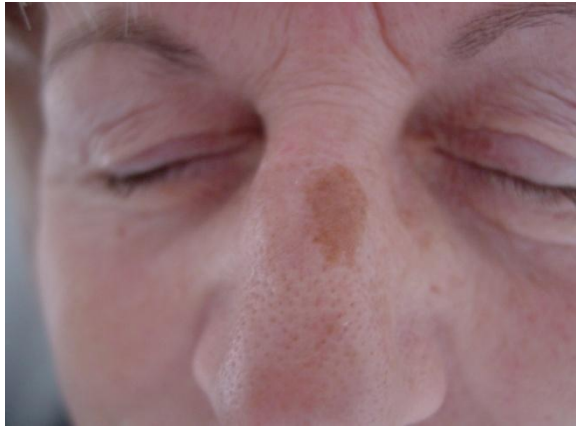

**BEFORE**



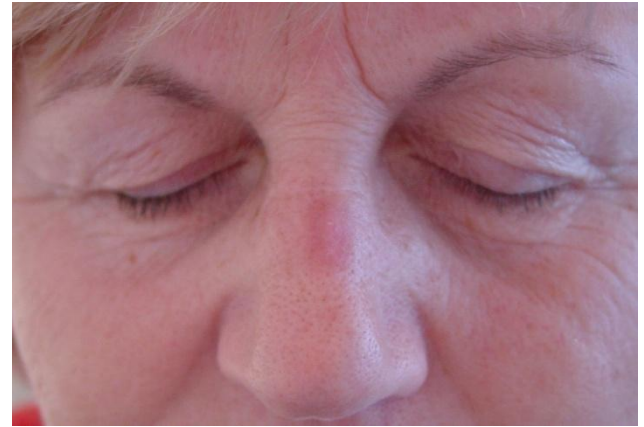

**AFTER**

# ACANTHOMA



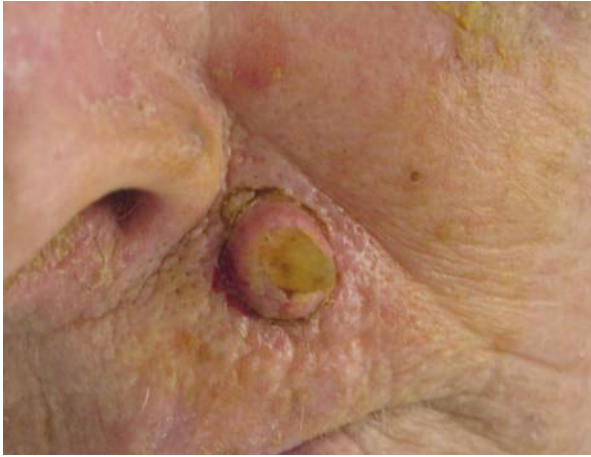

**BEFORE**



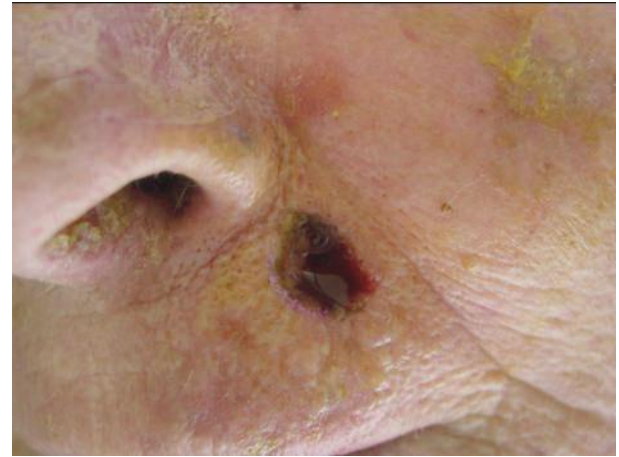

**AFTER**

# SEBORRHEIC KERATOSIS



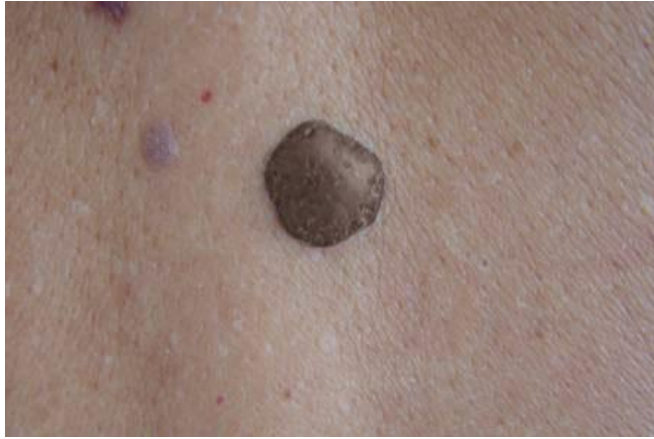

**BEFORE**



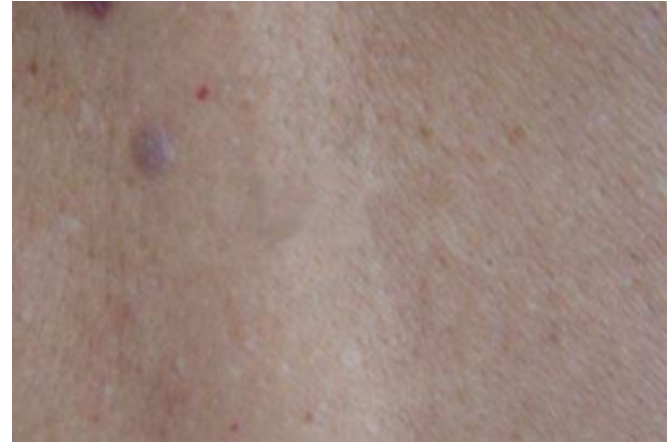

**AFTER**